



Figure 1: Submental intubation



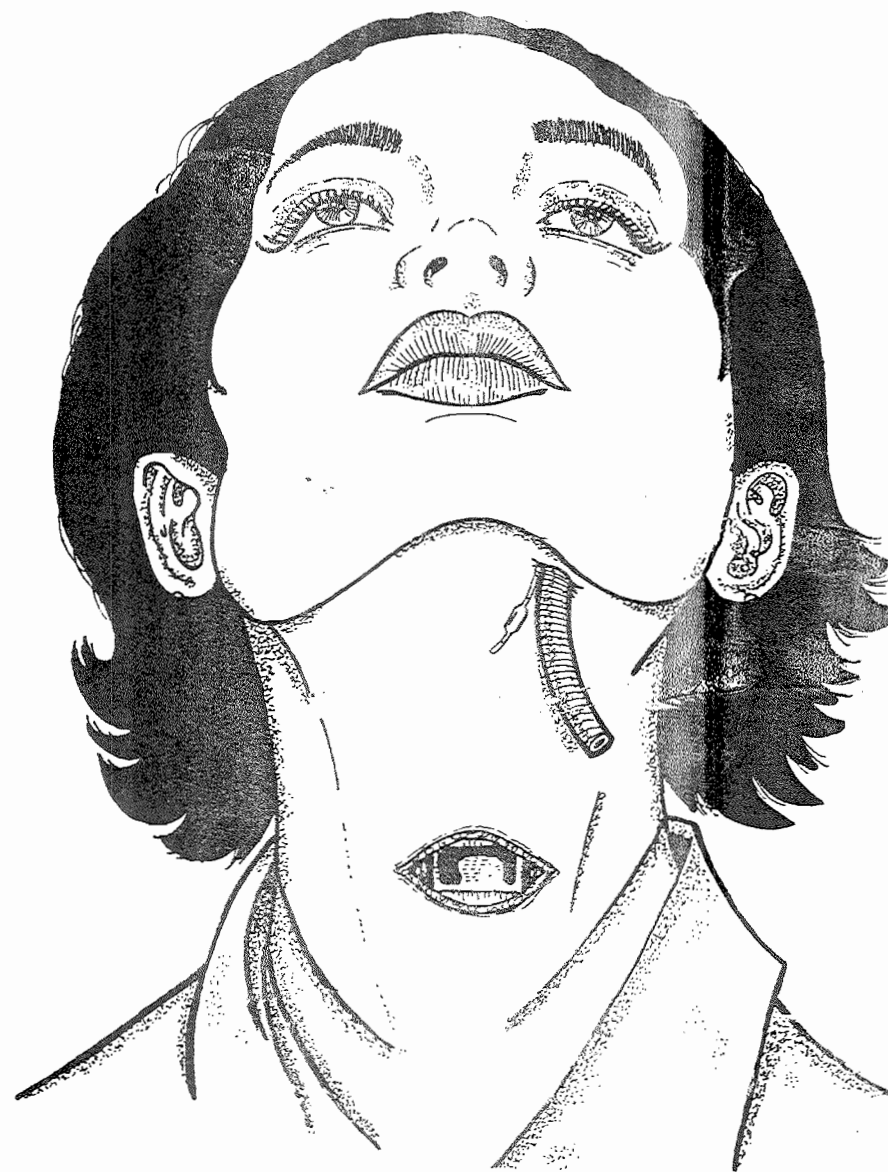

Figure 2: Incision of submental intubation compared with conventional tracheostomy